

Gen-Os®

A DUAL-PHASE BIOMATERIAL

Collagenated heterologous cortico-cancellous bone mix



A unique biotechnology

TECNOSS®: A UNIQUE PROCESS THAT ACCELERATES AND **GUIDES NATURAL BONE REGENERATION**

Tecnoss® developed and patented a unique biotechnology that prevents the ceramization phase of natural bone and preserves the tissue collagen, allowing an osteoclastic-type remodelling of the biomaterial similar to physiological bone turnover and delivering a product endowed with characteristics very similar to human mineral bone⁽¹⁾.

The combination of these factors allows a consistent new bone formation and a close contact between neo-formed bone and biomaterial.

COLLAGEN: A KEY FACTOR FOR BONE REGENERATION

Collagen has a key role in bone regeneration process in that:

- a) it acts as a valid substrate for platelet activation and aggregation
- b) it serves to attract and differentiate the mesenchymal stem cells present in the bone marrow⁽²⁾
- c) it increases the proliferation rate of the osteoblasts up to 2/3 times⁽³⁾
- d) it stimulates the activation of the platelets, osteoblasts and osteoclasts in the tissue healing process

OSTEOBIOL®: UNIQUE COLLAGENATED BIOMATERIALS

Thanks to the innovative Tecnoss® technology, the OsteoBiol® line has the following important characteristics:

- 1) absence of a foreign body response⁽⁴⁾
- 2) gradual resorption over time^(5,6)
- 3) stimulation/acceleration of physiological tissue healing process⁽²⁾
- 4) protection of the grafting site from infection (membranes)⁽⁷⁾
- 5) capability of carrying medication to the surgical site⁽⁸⁾

The Tecnoss® new generation of biomaterials, thanks to a revolutionary technology, goes beyond the simple role of aiding natural bone regrowth by stimulating and accelerating this vital physiological process.

Fig. A | Collagenic structure of OsteoBiol® Gen-Os® Source: Courtesy of Prof Ulf Nannmark, University of Göteborg, Sweden

Fig. B | Histology of bone grafted with Gen-Os® Courtesy of Prof. Ulf Nannmark, University of Göteborg, Sweden

Fig. C | Gen-Os® vial

- (1) Figueiredo M et al. J Biomed Mater Res B Appl Biomater, 2010 Feb;
- 92(2):409-419 (2) Brunelli G et al. Eur J Inflammat, 2011, Vol. 9, no. 3 (S), 103-107
- (3) Hsu FY et al. Biomaterials, 1999, 20:1931-1936 (4) Crespi R et al. Int J Oral Maxillofac Implants, 2011 Jul Aug; 26(4):866-72
- (5) Nannmark U, Sennerby L. Clin Implant Dent Relat Res, 2008 Dec; 10(4):264-70
- (6) Barone A et al. Clin Implant Dent Relat Res, 2012 Jun;14(3):373-9 Barone A et al. Clin Oral Implants Res, 2013 Nov;24(11):
- (8) Fischer K et al. Clin Oral Implants Res, 2015 Oct;26(10):1135-42. Epub 2014



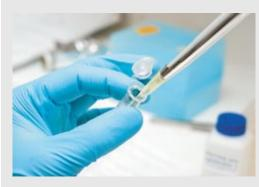



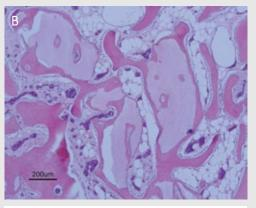





A dual-phase biomaterial



CHARACTERISTICS

A natural replicate of autologous bone, Gen-Os® conserves the same intimate structures⁽¹⁾ (matrix and porous form) and osteoconductive properties⁽⁵⁾. highly biocompatible and bioavailable, as recognized by tests made according to the ISO 10993 method conducted at the Eurofins Biolab.

Gen-Os® is gradually resorbable and provides support in bone neoformation helping to preserve the original graft

shape and volume (osteoconductive property)(4,9).

Moreover, thanks to its collagen content, the product facilitates blood clotting and the subsequent invasion of repairing and regenerative cells, favoring restitutio ad integrum of missing bone.

Because of its marked hydrophilia⁽¹⁰⁾, it can function as a carrier for selected medication and drugs.

HANDLING

Gen-Os® must always be hydrated and thoroughly mixed with a few drops of sterile physiological solution to activate its collagen matrix and to enhance its adhesivity; it can also be mixed with patient's blood.

Gen-Os® expands up to 50% in volume after hydration with sterile saline:

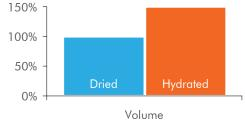

OsteoBiol® Gen-Os®

hydrated collagen contained in each granule also increases sensibily biomaterial adhesivity.

CLINICAL INDICATIONS OVERVIEW

Gen-Os® has been successfully used and documented for alveolar ridge preservation⁽¹¹⁾ in combination with *Evolution* membranes: the application of this biomaterial limits significantly the alveolar ridge width reduction that would naturally occur with spontaneous healing, preserving thus the alveolar ridge volume and allowing a correct second stage implant placement⁽¹²⁾. Gen-Os® is also indicated for lateral access maxillary sinus lift(9,13) and dehiscence regeneration⁽¹⁴⁾, always in association with *Evolution* membranes.

Ongoing studies are also proving its effectiveness in periodontal regeneration of deep intrabony defects⁽¹⁵⁾. Due to its collagen content, once hydrated Gen-Os® becomes very sticky and hydrophylic⁽¹⁰⁾: it combines therefore extremely well with blood and is very stable once applied into the grafting site.

Its cortico-cancellous composition allows a progressive resorption of osteoclastic type, with in parallel a similar rate of new bone formation⁽⁵⁾: these unique properties allow a very good graft volume preservation, a healthy new bony tissue and ultimately, a successful implant rehabilitation.

Tissue of origin

Cortico-cancellous heterologous bone mix

Tissue collagen

Preserved

Physical form

Slightly radiopaque granules

Composition

100% granulated mix

Granulometry

 $250-1000 \, \mu m$

Re-entry time

4/5 months, depending on grafting site characteristics

Packaging

Vial: 0.25 g, 0.5 g, 1.0 g, 2.0 g

GMDN code 38746



LATERAL ACCESS



PERI-IMPLAN1



INTRABONY DEFECTS



CRESTAL ACCESS SINUS LIFT OSTEOTOME TECHNIQUE



HORIZONTAL AUGMENTATION



ALVEOLAR REGENERATION

 ⁽⁹⁾ Cassetta M et al. Clin Oral Implants Res, 2015 oct;26(10):1180-4. Epub 2014 May 26
 (10) Figueiredo A et al. Mater Sci Eng C Mater Biol Appl, 2013 Aug 1;33(6):3506-13
 (11) Festa VM et al. Clin Implant Dent Relat Res, 2013 15(5): 707-713 Epub 2011 Nov 14

⁽¹²⁾ Cardaropoli D et al. Int J Periodontics Restorative Dent, 2008 Oct; 28(5):469-77

⁽¹³⁾ Barone A et al. Int J Oral Maxillofac Implants, 2005, 20: 519-525

⁽¹⁴⁾ Bottini LP et al. J Periodontol, 2012 Oct 29, Epub Ahead of Print (15) Esposito M et al. Eur J of Oral Impl 2015;8(3):233-244



Excellent clinical performances

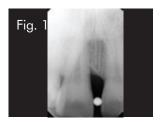

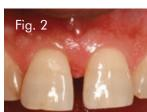

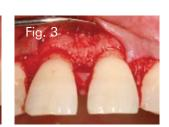

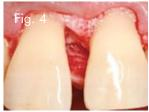

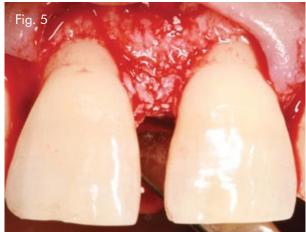

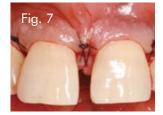

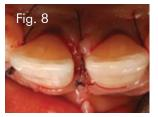

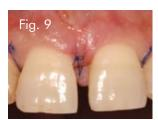

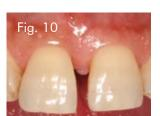

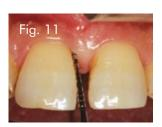

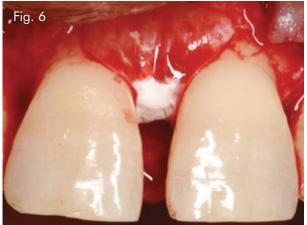

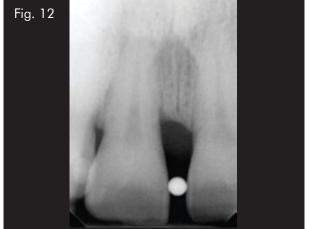

CASE REPORT

Periodontal regeneration

Sex: **male** | Age: **47**

Fig. 1 Pre-operative x-ray: 4-mm defect

Fig. 2 Pocket probing depth (PPD) 6 mm

Fig. 3 Flap elevation

Fig. 4 Intrabony defect

Fig. 5 Treatment with OsteoBiol® Gen-Os®

Fig. 6 Covering with OsteoBiol® Evolution

Fig. 7 Double sling suture

Fig. 8 Double sling suture - Occlusal view

Fig. 9 Healing after 1 week

Fig. 10 CAL gain of 3 mm after 9 months

Fig. 11 PPD 3 mm after 1 year

Fig. 12 X-ray after 1 year

Documentation provided by Dr **Sergio Matos** Coimbra, Portugal e-mail: sergiomatos1@sapo.pt

Bone substitute: OsteoBiol® Gen-Os® Membrane: OsteoBiol® Evolution COVANI U, AMERI S, CRESPI R, BARONE A
PRESERVAZIONE DEL PROCESSO ALVEOLARE CON OSSO
ETEROLOGO. CONSIDERAZIONI ISTOLOGICHE
ITALIAN ORAL SURGERY, 2004, VOL 3, 1: 17-23

CASSETTA M, CALASSO S, VOZZA I, DELL'AQUILA D
REHABILITATION OF ATROPHIC ALVEOLAR CRESTS WITH
CYLINDRICAL SANDBLASTED AND ACID ETCHED IMPLANTS: A PILOT
STUDY

EUR J IMPLANT PROSTHODONTICS, 2005; (3)1:133-144

BARONE A, CRESPI R, ALDINI NN, FINI M, GIARDINO R, COVANI U

MAXILLARY SINUS AUGMENTATION: HISTOLOGIC AND
HISTOMORPHOMETRIC ANALYSIS

INT J ORAL MAXILLOFAC IMPLANTS, 2005 JUL-AUG; 20(4):519-25

BARONE A, SANTINI S, SBORDONE L, CRESPI R, COVANI U

A CLINICAL STUDY OF THE OUTCOMES AND COMPLICATIONS
ASSOCIATED WITH MAXILLARY SINUS AUGMENTATION

NOT LORD MAXILLARY SINUS AUGMENTATION

INT J ORAL MAXILLOFAC IMPLANTS, 2006 JAN-FEB; 21(1):81-5

COVANI U, BARONE A, CORNELINI R, CRESPI R

CLINICAL OUTCOME OF IMPLANTS PLACED IMMEDIATELY AFTER

J PERIODONTOL, 2006 APR;77(4):722-7

DEL CORSO M

IMPLANT REMOVAL

SOFT TISSUE RESPONSE TO PLATELET RICH FIBRIN: CLINICAL EVIDENCES

COSMETIC DENT, 2008, 3: 16-20

CARDAROPOLI D, CARDAROPOLI G

PRESERVATION OF THE POSTEXTRACTION ALVEOLAR RIDGE: A CLINICAL AND HISTOLOGIC STUDY

INT J PERIODONTICS RESTORATIVE DENT, 2008 OCT; 28(5):469-77

NANNMARK U, SENNERBY L

THE BONE TISSUE RESPONSES TO PREHYDRATED AND COLLAGENATED CORTICO-CANCELLOUS PORCINE BONE GRAFTS: A STUDY IN RABBIT MAXILLARY DEFECTS

CLIN IMPLANT DENT RELAT RES, 2008 DEC;10(4):264-70. EPUB 2008 JAN 30

FIGUEIREDO M, HENRIQUES J, MARTINS G, GUERRA F, JUDAS F, FIGUEIREDO H

PHYSICOCHEMICAL CHARACTERIZATION OF BIOMATERIALS COMMONLY USED IN DENTISTRY AS BONE SUBSTITUTES - COMPARISON WITH HUMAN BONE

J BIOMED MATER RES B APPL BIOMATER, 2010 FEB; 92(2):409-19

CRESPI R, CAPPARÈ P, GHERLONE E

DENTAL IMPLANTS PLACED IN EXTRACTION SITES GRAFTED WITH DIFFERENT BONE SUBSTITUTES: RADIOGRAPHIC EVALUATION AT 24 MONTHS

J PERIODONTOL, 2009 OCT; 80(10):1616-1621

ROSSI R, SANTOS MORALES R, FRASCARIA M, BENZI R, SQUADRITO N PLANNING IMPLANTS IN THE ESTHETIC ZONE USING A NEW IMPLANT 3D NAVIGATION SYSTEM

EUR J ESTHET DENT, 2010 SUMMER; 5(2):172-88

SCARANO A, CARINCI F, ASSENZA B, PIATTELLI M, MURMURA G, PIATTELLI A VERTICAL RIDGE AUGMENTATION OF ATROPHIC POSTERIOR MANDIBLE USING AN INLAY TECHNIQUE WITH A XENOGRAFT WITHOUT MINISCREWS AND MINIPLATES: CASE SERIES

CLIN ORAL IMPLANTS RES, 2011 OCT;22(10):1125-30. EPUB 2011 JAN 20

PAGLIANI L, ANDERSSON P, LANZA M, NAPPO A, VERROCCHI D, VOLPE S, SENNERBY L

A COLLAGENATED PORCINE BONE SUBSTITUTE FOR AUGMENTATION AT NEOSS IMPLANT SITES: A PROSPECTIVE 1-YEAR MULTICENTER CASE SERIES STUDY WITH HISTOLOGY

CLIN IMPLANT DENT RELAT RES, 2012 OCT;14(5):746-58. EPUB 2010 OCT 26

Crespi r, Capparè p, Romanos Ge, Mariani e, Benasciutti e, Gherlone e

CORTICOCANCELLOUS PORCINE BONE IN THE HEALING OF HUMAN EXTRACTION SOCKETS: COMBINING HISTOMORPHOMETRY WITH OSTEOBLAST GENE EXPRESSION PROFILES IN VIVO

INT J ORAL MAXILLOFAC IMPLANTS, 2011 JUL-AUG; 26(4):866-72

FESTA VM, ADDABBO F, LAINO L, FEMIANO F, RULLO R
PORCINE-DERIVED XENOGRAFT COMBINED WITH A SOFT
CORTICAL MEMBRANE VERSUS EXTRACTION ALONE FOR IMPLANT
SITE DEVELOPMENT: A CLINICAL STUDY IN HUMANS

CLIN IMPLANT DENT AND RELAT RES, 2013 OCT;15(5):707-13. EPUB

CASSETTA M, RICCI L, IEZZI G, DELL'AQUILA D, PIATTELLI A, PERROTTI V RESONANCE FREQUENCY ANALYSIS OF IMPLANTS INSERTED WITH A SIMULTANEOUS GRAFTING PROCEDURE: A 5-YEAR FOLLOW-UP STUDY IN MAN

INT J PERIODONTICS RESTORATIVE DENT, 2012 OCT;32(5):581-9

ESPOSITO M, CANNIZZARO G, SOARDI E, PISTILLI R, PIATTELLI M, CORVINO V, FELICE P

POSTERIOR ATROPHIC JAWS REHABILITATED WITH PROSTHESES SUPPORTED BY 6 MM-LONG, 4 MM-WIDE IMPLANTS OR BY LONGER IMPLANTS IN AUGMENTED BONE. PRELIMINARY RESULTS FROM A PILOT RANDOMISED CONTROLLED TRIAL

EUR J ORAL IMPLANTOL, 2012 SPRING;5(1):19-33

CASSETTA M, RICCI L, IEZZI G, CALASSO S, PIATTELLI A, PERROTTI V USE OF PIEZOSURGERY DURING MAXILLARY SINUS ELEVATION: CLINICAL RESULTS OF 40 CONSECUTIVE CASES INT J PERIODONTICS RESTORATIVE DENT, 2012 DEC;32(6):E182-8

BOTTINI LP, RICCI L, PIATTELLI A, PERROTTI V, IEZZI G

BUCCO-LINGUAL CRESTAL BONE CHANGES AROUND IMPLANTS IMMEDIATELY PLACED IN FRESH SOCKETS IN ASSOCIATION OR NOT WITH PORCINE BONE: A NON-BLINDED RANDOMIZED CONTROLLED TRIAL IN HUMANS

J PERIODONTOL, 2012 OCT 29, EPUB AHEAD OF PRINT

FIGUEIREDO A, COIMBRA P, CABRITA A, GUERRA F, FIGUEIREDO M COMPARISON OF A XENOGENEIC AND AN ALLOPLASTIC MATERIAL USED IN DENTAL IMPLANTS IN TERMS OF PHYSICO-CHEMICAL CHARACTERISTICS AND IN VIVO INFLAMMATORY RESPONSE MATER SCI ENG C MATER BIOL APPL, 2013 AUG 1;33(6):3506-13. EPUB 2013 MAY 3

KOLMAS J, SZWAJA M, KOLODZIEJSKI W

SOLID-STATE NMR AND IR CHARACTERIZATION OF COMMERCIAL XENOGENEIC BIOMATERIALS USED AS BONE SUBSTITUTES

J PHARM BIOMED ANAL, 2012 MAR 5;61:136-41. EPUB 2011 NOV 25

CASSETTA M, PERROTTI V, CALASSO S, PIATTELLI A, SINJARI B, IEZZI G BONE FORMATION IN SINUS AUGMENTATION PROCEDURES USING AUTOLOGOUS BONE, PORCINE BONE, AND A 50 : 50 MIXTURE: A HUMAN CLINICAL AND HISTOLOGICAL EVALUATION AT 2 MONTHS CLIN ORAL IMPLANTS RES, 2014 MAY 26 EPUB AHEAD OF PRINT

FISCHER KR, STAVROPOULOS A, CALVO GUIRADO JL, SCHNEIDER D, FICKLS

INFLUENCE OF LOCAL ADMINISTRATION OF PAMIDRONATE ON EXTRACTION SOCKET HEALING – A HISTOMORPHOMETRIC PROOF-OF-PRINCIPLE PRE-CLINICAL IN VIVO EVALUATION CLIN ORAL IMPLANTS RES, 2014 SEP 15 EPUB AHEAD OF PRINT

SCARANO A, MURMURA G, SINJIARI B, ASSENZA B, SOLLAZZO V, SPINELLI G, CARINCI F

EXPANSION OF THE ALVEOLAR BONE CREST WITH ULTRASONIC SURGERY DEVICE: CLINICAL STUDY IN MANDIBLEINT J IMMUNOPATHOL PHARMACOL, 2011 APR-JUN; 24(2 SUPPL):71-5

SCARANO A, PIATTELLI A, MURMURA G, IEZZI G, ASSENZA B, MANCINO C DELAYED EXPANSION OF THE ATROPHIC MANDIBLE BY ULTRASONIC SURGERY: A CLINICAL AND HISTOLOGIC CASE SERIES INT J ORAL MAXILLOFAC IMPLANTS, 2015 JAN-FEB:30(1):144-9

ESPOSITO M, GRUSOVIN MG, LAMBERT F, MATOS S, PIETRUSKA M, ROSSI R, SALHI L, BUTI J

THE EFFECTIVENESS OF A RESORBABLE BONE SUBSTITUTE WITH A RESORBABLE MEMBRANE IN THE TREATMENT OF PERIODONTAL INFRABONY DEFECT - A MULTICENTER RANDOMISED CONTROLLED TRIAL

EUR J ORAL IMPLANTOL, 2015;8(3):233-244

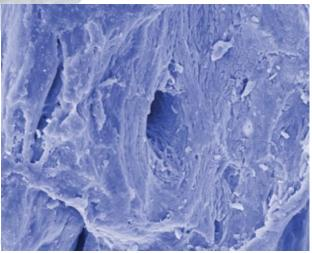

SEM image of a Gen-Os® granule Courtesy of Prof. Ulf Nannmark, University of Göteborg



A DUAL-PHASE BIOMATERIAL

Collagenated heterologous cortico-cancellous bone mix



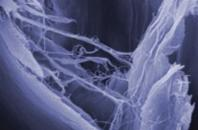

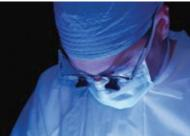

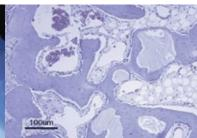

Tecnoss s.r.l. is an innovative, globally active company that develops, produces and documents premium-quality xenogenic biomaterials by the brands Tecnoss® and OsteoBiol®.

Its 20 years of research led to its patent-protected production process that ensures neutralization of antigenic components in order to achieve biocompatibility, while preserving the natural collagen matrix inside the biomaterial.

Tecnoss® products comply with highest quality standards such as ISO 10993, ISO 13485 (notified body Kiwa Cermet) and 93/42/EC (notified body CE 0373).

osteobiol.com

Tecnoss® Dental

Via Torino, 23 10044 Pianezza (TO) | Italy Tel +39 011 9682823 Fax +39 011 9787577 info@tecnoss-dental.com

www.osteobiol.com

International Sales & Marketing

Authorized Distributor





